# Official Publication of the International Society of Hair Restoration Surgery

# FORUM

VOLUME 33 | NUMBER 2 MARCH/APRIL

2023

HAIR TRANSPLANT FORUM INTERNATIONAL

# IN THIS ISSUE

An Operation Restore Project: Procedure to Reconstruct the Eyebrows in a Victim of Scalp Avulsion from the Amazon

# **PLAN TO ATTEND!**





# **Common FUE Graft Harvesting Problems and Solutions**

Parsa Mohebi, MD, FISHRS | Los Angeles, California, USA | pmohebi@parsamohebi.com Michael Pan, MD | Los Angeles, California, USA

#### **ABSTRACT**

Technological innovation in follicular unit excision (FUE) has made graft harvesting more efficient than ever, allowing surgeons to increase the number of grafts they can obtain in a single session. Factors such as scalp quality and follicular characteristics such as thickness, length, and curvature of hair follicles vary between individuals, which is why device settings and technique must be personalized for each patient. When performing a hair transplant, the surgeon needs to be able to receive regular feedback about the quality of grafts being excised so that the technique can be corrected accordingly throughout the procedure. We describe common problems and solutions that may occur during the harvesting of grafts via FUE: tethering, capping, skeletonized follicles, aspiration, transections, paring, and broken follicles. This article builds upon principles previously published in "Dynamics of FUE."

Keywords: capping, FUE technique, graft harvesting, transection, skeletonized, tethering

This article is open access and may not be copied, distributed, or modified without written permission from the International Society of Hair Restoration Surgery.

# **IDEAL FOLLICULAR UNIT EXTRACTION**

Ideal FUE results in a complete follicular unit graft with each excision attempt. One of the most important indicators of a successful complete excision is the slight elevation of the graft above the skin. After the surgeon scores the graft, the potential energy from the anchor system is transformed into kinetic energy, which slightly elevates the graft 1-2mm above the surrounding skin. The elevated skin cap should be parallel to the scalp and not twisted. The grafts are then removed from the scalp without much effort. When examined, an ideal follicular unit does not have any damage throughout its length and all follicles are held together by a skin cap.

### THE IMPORTANCE OF CONSTANT FEEDBACK

We perform FUE using a team-based approach. The surgeon scores the grafts while a technician "chases" behind the surgeon on the scalp and removes the grafts, typically with forceps. Since the scoring by the surgeon is usually faster than the removal by the technician, the technician needs to be able to recognize and communicate any problems to the surgeon to prevent further follicular damage. It is also advisable for the surgeon to periodically ask the technician to "check" several grafts in a new area of the scalp before proceeding to ensure that the settings and technique are appropriate.

We present common problems that can be identified by the surgeon or technician, organized into two categories: inappropriate punch depth and incorrect approach angle.

#### PROBLEMS WITH INSUFFICIENT PUNCH DEPTH

The punch device should be set to the minimum depth required for the graft to be liberated with minimal force. When the punch depth is insufficient, the follicular unit will remain attached to the anchoring system in the superficial dermis, making removal difficult. Insufficient punch depth can create the following three problems: tethering, capping, and skeletonized follicles.

### **Tethering**

Tethering is when a scored or excised follicle cannot be easily removed by a one- or two-handed technique by the removing technician using forceps. Tethered grafts require excessive force to be removed

> PAGE 54

49

or may not be able to be removed at all. The surgeon may notice the technician is falling behind since removal is not as efficient. The technician can also notify the surgeon when they have to spend too much time or apply too much force removing the scored grafts.

How to correct: Increasing punch depth will usually rectify tethering. Punch length increases should be done in small increments to avoid sharp dissection and transection of the grafts. We recommend a starting punch length of 2.5mm and increasing by increments of 0.2mm at a time for scalp hair harvesting when indicated. The starting punch depth could be different for other donor areas, such as facial and body hair. This increment could be less in beard hair harvesting. With every increase, a few grafts should be tested for tethering, and if it still needs to be improved, this action should be repeated until grafts can be removed without much effort.

# Capping

Capping is when the scored cutaneous layer of the graft, or the skin cap, is removed while the hair shaft and follicle remain anchored. The punch has not completely cut through the anchoring system, causing the follicle to remain in the skin.

How to correct: Similar to tethering, increasing the punch length in increments should first be attempted. Capping generally requires more aggressive depth adjustment than tethering. If the surgeon is using a device that allows for multiphasic excision, increasing the time or the power of the second phase (either by adding speed or increasing the arc of the oscillation) can be helpful. Finally, manually advancing the punch with slightly more force can sometimes add 0.2 to 0.4mm more depth, which may be sufficient to release the graft.

# Skeletonized Follicle

A high-quality graft should contain the entire hair shaft and bulb surrounded by a thin translucent layer representing the follicular root sheath, which consists of the connective tissue sheath, outer root sheath, and inner root sheath. When the hair shaft is missing these layers, it may appear "naked" or skeletonized (Figure 1). This occurs when the follicle remains slightly anchored such that when the technician pulls on the hair shaft with forceps, the hair shaft

FIGURE 1. Skeletonized follicle missing the translucent layer of the follicular root sheath (red arrow).



detaches from its root sheath, leaving it behind in the skin. Without this vital root sheath, the follicle may have poor or no chance of survival.

How to correct: If skeletonized follicles occur, the same principles associated with capping/tethering apply but to a smaller degree as most of the graft is liberated.

# PROBLEMS WITH EXCESSIVE PUNCH DEPTH Aspiration

Aspiration occurs when the graft enters the lumen of the punch, especially in devices with suction. If the punch depth is too great or the surgeon applies too much axial force, the punch will cut through the adipose-rich subcutaneous layer of the follicle, causing it to prematurely detach from the skin and be aspirated into the punch.

How to correct: Because punch depth can be affected by manual force, aspiration can occasionally happen even when the punch length is set appropriately. If the surgeon finds that aspiration is happening too frequently, such that grafts are being lost and the procedure is inefficient, we recommend decreasing manual force and then the length of the punch by a small increment of 0.2mm. With every decrease in punch length, it is important to work together with the technician to remove a few grafts to ensure that the change does not overcompensate, resulting in tethering or other problems with insufficient punch depth. Ideally, the surgeon should stop adjustments when no more grafts are aspirated into the punch without any tethering, capping, or skeletonization.

#### PROBLEMS WITH INCORRECT APPROACH ANGLE

One of the most important goals of the FUE technique is to harvest intact follicles by reducing the rate of transection. Transection is when the punch cuts some or all of the hair shafts in a follicular unit during the process of scoring. This occurs when the punch does not align correctly with the hair follicle, causing the sharp edges of the punch to cut through the follicle prematurely. We define the approach angle as the angle between the punch's longitudinal axis and the skin's surface. Ideally, the approach angle should be as close as possible to the internal angle, which is usually slightly different than the external angle. The internal angle of hair is generally deviated slightly from the external angle in the shape that the hair follicle gets closer to the vertical line. When a follicle is transected, the surgeon may notice that the graft may elevate excessively, twist, or not elevate at all. Depending on whether the approach angle is too large or small, the following problems may occur: complete transection, partial transection, paring, or broken follicles.

## **Complete Transection**

Complete transection is when the entire follicular unit

is severed above the bulb (Figure 2). The surgeon can immediately recognize this problem because the graft will not have the release of kinetic energy that allows it to elevate above the skin. When a completely transected graft is removed, the skin cap will contain only the top portion of the follicles with no follicular bulb.

FIGURE 2. Complete transection of grafts. Note that there are no visible follicular bulbs.

How to correct: Complete transections should be recognized and corrected immediately to prevent further graft damage. It can be difficult to determine the cause of a complete transection. Teamwork is important as the surgeon should ask the technician to work closely with them to excise and remove grafts sequentially as the surgeon evaluates the type and angle of transection and troubleshoots their technique with different approach angles and movements until an intact graft is obtained.

FIGURE 3. Intact follicular unit with dorsal (red arrow) and ventral (green arrow) orientations marked based on the curvature of the follicles and skin cap.

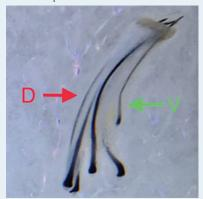

# **Partial Transection**

A partial transection (PT) occurs when one or more hair shafts within a follicular unit are transected while at least one hair shaft remains intact. This is the most common type of transection and it can be classified according to whether the transected follicles are dorsal (superficial) or ventral (deep) in relation to the skin surface. We orient the graft as it

appears in the skin by following the curvature of an intact hair shaft and the direction of the skin cap and then assign a dorsal and ventral side (Figure 3).

FIGURE 4. Partial transection of the dorsal follicles in two grafts.

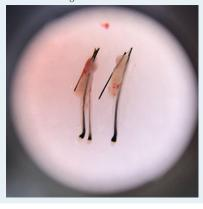

FIGURE 5. Partial transection in the ventral follicles in two grafts.

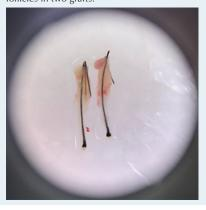

Partial transection dorsal (PTD) occurs when the approach angle is too large, causing the punch to cut through the most superficial (dorsal) hair shafts within the follicular unit (Figure 4).

How to correct: The surgeon should orient the punch with a more acute angle in relation to the skin.

**Partial transection** ventral (PTV) occurs when the approach angle is too small, causing the punch to cut through the most ventral hair shafts within the follicular unit. PTVs can occur in the superior portion of the occipital donor area where hair grows more perpendicularly to the skin, or in any area if a surgeon overcompensates by directing the punch too acutely (Figure 5).

How to correct: The surgeon should orient the punch with a less acute angle in relation to the skin.

Partial transection lateral (PTL) occurs when the punch is off-center or tilted away from the direction of the hair follicle, causing a premature transection of the more lateral hair shafts (Figure 6). PTLs can also occur



more frequently in follicular units with significant splay.

How to correct: Using proper loupes that provide good ste-

How to correct: Using proper loupes that provide good stereotactic magnification can assist the surgeon in orienting and centering the punch directly at the hair follicle with zero tilt.

#### **Paring**

Paring is one step before partial transection, and it is when a part of the follicular sheath is cut longitudinally by the cutting edge of a sharp punch (Figure 7). Paring is a milder version of partial transection as the hair shafts remain intact. Paring is a precursor of transection, and if the approach angle is not corrected, it can lead to transection of follicles.

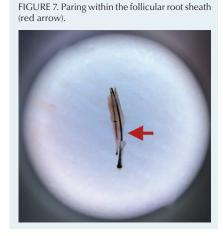

How to correct: The same principles of partial transection apply for paring. The approach angle and advancement of the punch should be corrected based on the surface on which the paring occurs (dorsal, ventral, lateral). For example, if the paring is noted on the dorsal aspect of a graft, the punch should be angled more acutely in relation to the skin surface.

#### Broken follicle

A broken follicle is an intact follicle that has been injured at some point along its length, causing the follicle to bend or separate (Figure 8). Broken follicles usually occur when the sharp cutting edge puts a dent in the external layers of the follicle due to an incorrect punch angle or when the punch is advanced too deeply.

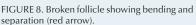

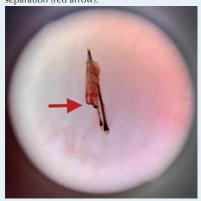

PAGE 56

How to correct: There are several methods to avoid a broken follicle: adjust the punch angle to keep the cutting edge away from the follicle, use the minimal effective punch depth that will liberate the follicle, or use flared punches to keep the cutting edge away from the follicles.

#### **CONCLUSION**

As FUE becomes more technologically advanced, hair transplant surgeons can perform bigger and more complex surgeries involving a greater number of grafts per session. We believe that more effective recognition and communication of problems that may arise during FUE graft harvesting will allow the surgeon and the team to yield more high-quality, intact grafts. Table 1 gives a brief summary of some of the common problems encountered and how to correct them.

#### Reference

1. Mohebi P, Straga J. Dynamics of FUE. *Hair Transplant Forum Int'l*. 2017;27(6):232-236. ■

Table 1. Summary of Common Problems During FUE Graft Harvesting

	Problem	Description	Correction
Problems with	Tethering	Description Graft requires excessive force to	Increase length of punch by small
insufficient	rethering	be removed or may not be able	increase length of punch by small increments (0.2mm) and test a
punch depth		to be removed at all.	few grafts with technician with
punch depth	Capping	Scored cutaneous layer of the	every increase until grafts can be
	Capping	graft (skin cap) is removed while	removed easily.
		the follicular unit remains	removed easily.
		anchored.	Manually apply more force during
	Skeletonized	Graft does not contain the thin	each excision, which can provide
	follicles	translucent layer representing	0.2-0.4mm more depth.
	Tollicles	the follicular root sheath.	0.2-0.4mm more depth.
Problems with	Assisstian	Graft immediately enters the	Decrease length of the numb hy
excessive punch	Aspiration	lumen of the punch after being	Decrease length of the punch by small increments (0.2mm) until
depth		scored.	aspiration stops. Work with
чери		scoreu.	technician to ensure that change
			does not overcompensate and
			result in tethering.
Problems with	Complete	Entire graft is severed above the	Cause is multifactorial and can be
incorrect	transection	bulb.	difficult to identify. Work closely
approach angle	transcetion	Suis.	with technician and troubleshoot
approach angle			with different approach angles.
	Partial	Approach angle is too large,	Orient the punch with a more
	transection	causing the punch to cut	acute angle in relation to the skin.
	dorsal	through the most dorsal hair	deate drigic in relation to the skin.
	acroa.	shafts within the follicular unit.	
	Partial	Approach angle is too small,	Orient the punch with a less acute
	transection	causing the punch to cut	angle in relation to the skin.
	ventral	through the most ventral hair	
		shafts within the follicular unit.	
	Partial	Punch is off-center or tilted	Using proper loupes that provide
	transection	away from the direction of the	good stereotactic magnification to
	lateral	hair follicle, causing a premature	orient the punch directly at the
		transection of the more lateral	hair follicle with zero tilt.
		hair shafts.	
	Paring	Follicular sheath is cut in	Approach angle should be
	_	longitudinal fashion. Paring is a	corrected based on the surface
		milder version of partial	that the paring occurs (dorsal,
		transection as the hair shafts	ventral, lateral), similar to partial
		remain intact.	transections.
Multifactorial	Broken	Bending or separation of a	Adjust the approach angle and use
	follicle	follicle due to stress at some	flared punches to keep the cutting
		point along the length of the	edge away from the follicle. Use
		follicle.	the minimal effective punch depth
			that will liberate the follicle.